

Journal of Pharmaceutical Research International

Volume 35, Issue 29, Page 17-23, 2023; Article no.JPRI.108099 ISSN: 2456-9119 (Past name: British Journal of Pharmaceutical Research, Past ISSN: 2231-2919, NLM ID: 101631759)

Assessment of the Cytomorphology of the Cerebral Cortex of Wistar Rats Exposed to Eliozu Dumpsite Leachate

Weleh I. lyke ^{a*}, Siyeofori, Dede ^b and Wihioka, Tonye Joy ^b

^a Department of Human Physiology, Faculty of Basic Medical Sciences, University of Port Harcourt, Rivers State, Nigeria. ^b Rivers State Primary Health Care Management Board, Nigeria.

Authors' contributions

This work was carried out in collaboration among all authors. All authors read and approved the final manuscript.

Article Information

DOI: 10.9734/JPRI/2023/v35i297453

Open Peer Review History:

This journal follows the Advanced Open Peer Review policy. Identity of the Reviewers, Editor(s) and additional Reviewers, peer review comments, different versions of the manuscript, comments of the editors, etc are available here: https://www.sdiarticle5.com/review-history/108099

Original Research Article

Received: 06/09/2023 Accepted: 01/11/2023 Published: 15/11/2023

ABSTRACT

The cerebral cortex is the outermost layer of the cerebrum and plays a critical role in various cognitive, sensory and motor functions. It is highly folded and has distinct regions responsible for different functions. Leachate refers to the liquid that forms when water percolates through waste materials, such as landfills and dumpsite picking up various organic and inorganic compounds along the way. It is a complex mixture of chemicals, including heavy metals, volatile organic compounds (VOC) and other potentially harmful substances. Eliozu dumpsite is one of the biggest dumpsite in Port Harcourt metropolis. It receives deposits of both domestic and industrial wastes from Port Harcourt, these wastes are dumped untreated, and thus may pose serious environmental risks to inhabitants in the area. The present study focuses on the assessment of the cytomorphology of the cerebral cortex exposed to Eliozu dumpsite leachate using Wistar rats as model. Twenty five (25) male Wistar rats were divided into five groups of five animals each; the leachate was collected from the dumpsite and water from near-by borehole also collected. Group 1

^{*}Corresponding author: E-mail: iyke_wele@yahoo.com;

J. Pharm. Res. Int., vol. 35, no. 29, pp. 17-23, 2023

which served as control group received 1ml of commercial bottle water, group 2 received 1ml of borehole water 1kilometer from the dumpsite, groups 3, 4 and 5 received different concentration of the leachate in 10%, 50% and 100% for ninety days, the animals were sacrificed after being anesthetized with chloroform vapor, the brains were collected and put in 10% formaldehyde, sectioned and stained with haematoxylin and eosin (H&E), special stain Gorgon and Sweet for histopathological studies. The slides were placed in a light microscope and analyzed by a consultant Anatomy pathologist. The results revealed that the Eliozu dumpsite leachate does have deleterious effect on the cytomorphology of the cerebral cortex. Eliozu dumpsite leachate has shown deleterious effect on cerebral cortex which is an indication of toxicity that may cause brain death to the experimental animals. Therefore, it is recommended that continued research, education and public awareness are essential to promote sustainable waste management practices and safeguard the integrity of the cerebral cortex.

Keywords: haematoxylin; cerebral cortex; leachate; hepatic toxicity.

1. INTRODUCTION

Leachate refers to the liquid that forms when water percolates through waste materials, such as landfills and dumpsite picking up various organic and inorganic compounds along the way. It is a complex mixture of chemicals, including heavy metals, volatile organic compounds (VOC) and other potentially harmful substances [1].

"The cerebral cortex is the outermost layer of the cerebrum and plays a critical role in various cognitive, sensory and motor functions. It is highly folded and has distinct regions responsible for different functions. Structurally, the cerebral cortex is composed of six layers, numbered from the outermost (Layer I) to the deepest (Layer VI). The cortex is divided into four lobes: the frontal. parietal, temporal and occipital lobes each associated with different functions. A number of incidences have been reported previously where leachate had contaminated the surrounding soil and polluted the underground water acquifer or nearby surface water" [2]. "Study also reported that exposure to dump site leachate and (or) drinking water from a nearby source may cause significant hepatic toxicity in Wistar rats" [3]. "Also, haematological toxicity has been reported in solid waste workers in Port Harcourt Nigeria; which was attributed to exposure to chemicals in solid wastes" [4]. "Some earlier reports stated that exposure to leachate cause the decrease in gonado-somatic index value and shrinking oocyte diameter of female Nile Tilapia" [5]. "Eliozu dumpsite is one of the biggest dumpsite in Port Harcourt metropolis. It receives deposits of both domestic and industrial wastes from Port Harcourt, these wastes are dumped untreated, and thus may pose serious environmental risks to inhabitants in the area and entire Port Harcourt population directly or indirectly" [6].

"Despite its potential hazardous nature to Port Harcourt metropolis, no study has been done on the assessment of the cytomorphology of the cerebral cortex exposed to Eliozu dump site leachate on human population living around the vicinity. Residents near the dumpsite are oblivion of the possible contamination of water sources from leachate" [7,4] Thus, the need for the present research. This study therefore, assess the cytomorpology of cerebral cortex of wistar rats exposed to Eliozu dumpsite leachate and is part of a more extensive assessment of the potential toxicological effects of this leachate apparently ignored by municipal authorities in Port Harcourt, Nigeria

2. MATERIALS AND METHODS

2.1 Collection of Leachate

Raw leachate was collected from leachate well at Eliozu dump site in Port Harcourt, Nigeria. The leachate sample was taken to the laboratory in a clean plastic container, where it was filtered using Whatmann No. 42 filter paper to remove particles. The suspended filtrate was centrifuged at 3000 rpm using Techmel and Techmel USA (model: 80-2) for 10 minutes and the supernatant fluid obtained was considered as stock samples (100%) and labeled as Eliozu dumpsite leachate (EDL) and stored at 4°C. The following concentrations were thus determined, 10%, 50% by dilution of the leachate with distilled water.

2.2 Experimental Animals

Twenty-five (25) Wistar rats with average weight of 170 g were obtained from the animal house unit of Faculty of Basic Medical Sciences, University of Port Harcourt, Nigeria. The animals were acclimatized for 14 days under standard laboratory conditions of 12- hour dark and light cycle with free access to standard feeding chow and drinking water *ad libitum*. The animals were treated according to the guide for the Care and use of laboratory animals.

2.3 Experimental Design

Following two weeks of acclimatization, the rats were divided into five groups of five Wistar rats each. Group 1 served as the control and received 1ml of commercial bottled water; Group 2 received 1ml of water obtained from borehole about 1km from the dumpsite; while Groups 3, 4 and 5 received 1ml of 10% of leachate concentration, 50% of leachate concentration and 100% of leachate concentration respectively. All administrations were given once daily using an orogastric cannula for 90 consecutive davs. On the 91st dav however. the animals were anaesthetized using chloroform vapor and the brain harvested for histological assessment.

2.4 Histopathological Examination

Immediately the brain tissue samples from the experimental model were collected, the brain tissues were immersed in a fixative solution (4% paraformaldehyde) to preserve the cellular structures, after fixation, the tissue samples were dehydrated. embedded in paraffin blocks and sectioning into thin slices (about 5-10µ thick) using microtome. The staining method involved the use of hematoxylin and eosin (H&E) which allows visualization of overall tissue structures and Gorgon and Sweet special used for the histochemical stain was pathologist assessment. Trained was consulted for the accurate assessment and interpretation of cytomorphological changes in the cerebral cortex exposed to Eliozu dump site leachate.

3. RESULTS AND DISCUSSION

In developing countries paucity of suitable technological choices could be the reason solid waste are dumped [8] Exposure to leachate causes health risk. The physicochemical properties of Eliozu dumpsite leachate is higher compared with the accepted values of National Environmental Standard Regulations Enforcement Agency as described by Weleh et al. [4].

The neurologic lesions in the cerebral cortex of wistar rats exposed to eliozu dumpsite leachate observed in this present study suaaest neurotoxic oxidative damage. Neuronal necrosis observed in the treated rats is as a result of disruption of structural and functional integrity of cell membrane. It is possible that pro-oxidant metals (Arsenic) in the leachate reacted with lipid hydroperoxides of the brain (cerebral cortex) cell membrane to interfere with the structural integrity of the neuronal membrane; this is in consonance with reports of Chaltopadhyay et al. [9], Jomova et al. [10]. The occurrence of the inflammatory neurons, neuronal necrosis and proliferating astrocytes associated neurodegeneration in the leachate treated rats suggests reactive oxygen species formation and subsequent disruption of metabolic enzyme. These may have activated neuronal accidental cell death (necrosis) and or neuronal programmed cell death (apoptotic) Inflammatory pathway [11,12]. cells are associated with spongiosis, neurodegeneration of the pyramidal cells and swollen endothelial cells. The presence of the oedema suggests obstruction of cellular fluid flow in the brain cells. [13,14]. Neurodegeneration in the pyramidal cells may alter impulse conduction or transmission to higher place that will enhance motor coordination of the body [15].

Histochemical stain for the cerebral cortex is to identify reticulin fibers which are essential for the recognition of stroma that is produced by cells of (meningiothelial mesodermal origin cells). Reticulin is one such component that forms an integral part of stroma skeleton; it is present under basement membrane, on the surface of adipose tissue [16]. Reticulin fibers (collagen III) are supporting fibers measuring 20nm in diameter, these fibers provide support for the follicular dendritic cells and important for the functioning of the astrocyte [17]. In our present study, we observed that there was abundant quantity of Gorgon and sweet stain in the Port Harcourt (Eliozu) dumpsite leachate exposed rats while compared with the control. This study is similar with earlier report by Beatriz and Lopez, [18] on diagnostic histochemistry in neuropathology where reticulin fibers are used to determine fibrous tumor components of glial tumor or if neoplastic tissue is present in the parenchyma of the nervous system [19]. The prominent reticulin deposition or desmoplasia indicates glial or mixed glioneuronal tumors like pleomorphic xanthoastrocytes, desmoplastic ganglioglioma [20,21,22,23].

lyke et al.; J. Pharm. Res. Int., vol. 35, no. 29, pp. 17-23, 2023; Article no.JPRI.108099

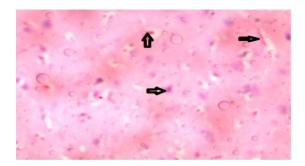

Plate 1. Photomicrograph of cerebral cortex Mag X400 H&E group 1 (commercial bottle water) showing normal cerebral cortex with pyramidal cells, Astrocytes and blood vessels

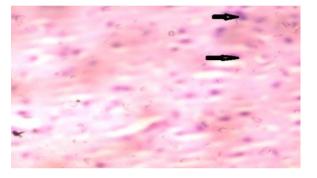

Plate 3. Photomicrograph of cerebral cortex Mag X400 H&E group 3 (EDL10%) showing diffused vacoulation of the neuronal cytoplasm (spongiosis)

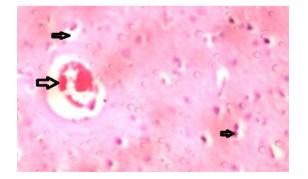

Plate 5. Photomicrograph of cerebral cortex Mag X400 H&E group 5 (EDL100%) showing vacuolation of the neuronal cytoplasm, inflammation of neuron and thrombosis

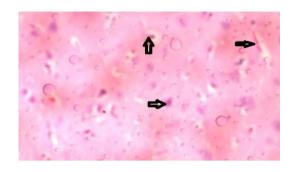

Plate 2. Photomicrograph of cerebral cortex Mag X400 H&E group 2 (near-by borehole water 1km). Showing normal cerebral cortex with pyramidal cells, Astrocytes and blood vessels

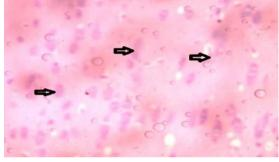

Plate 4. Photomicrograph of cerebral cortex Mag X400 H&E group 4 (EDL50%) showing neuronal necrosis with proliferating astrocytes



Plate 6. Photomicrograph of cerebral cortex Mag X400 Gordon and Sweet stain group 1 (commercial bottle water) showing normal cerebral cortex with pyramidal cells and Astrocytes

lyke et al.; J. Pharm. Res. Int., vol. 35, no. 29, pp. 17-23, 2023; Article no.JPRI.108099



Plate 7. photomicrograph of cerebral cortex Mag X400 Gordon and Sweet stain group 2 (near-by borehole water 1km) showing high concentration of reticular fibres in cerebral cortex

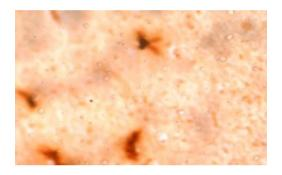

Plate 9. Photomicrograph of cerebral cortex Mag X400 Gordon and sweet stain group 4 (EDL 50%) showing high concentration of reticular fibres in cerebral cortex

4. CONCLUSION

The cerebral cortex is a vital part of the brain responsible for complex cognitive functions. Exposure to Eliozu dumpsite leachate with its toxic constituents poses serious threats to the cerebral cortex and overall brain health. Understanding and addressing these potential hazards through effective management practices and regulations will be crucial in ensuring the well-being of individuals and the environment. Continued research, education and public awareness are essential to promote sustainable waste management practices and safeguard the integrity of the cerebral cortex.

CONSENT

It is not applicable.

ETHICAL APPROVAL

It is not applicable.



Plate 8. photomicrograph of cerebral cortex Mag X400 Gordon and sweet stain group 3 (EDL 10%) showing high concentration of reticular fibres in cerebral cortex

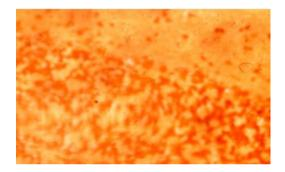

Plate 10. Photomicrograph of cerebral cortex Mag X400 Gorgon and sweet stain group 5 (EDL 100%) showing high concentration of reticular fibres in cerebral cortex

COMPETING INTERESTS

Authors have declared that no competing interests exist.

REFERENCES

- Iyke I, Weleh Owunari. A Georgewill, Victor D Dapper. Effect of Port Harcourt (Eliozu) Landfill leachates on oxidative stress using oxidative stress markers in wistar rats. Journal of Environmental Science, Toxicology and Food Technology (IOSR-JESTFT). 2020;13(4):01-04
- Al Sabbagh MK, Velis CA, Wilson DC, Cheeseman CR. Resource management performance in Bahrain: A systematic analysis of municipal waste management, secondary material flows and organizational aspects. Waste Management Research. 2012'30:813-824.

- Subhasini Sharma, Kalpana Sharma, Oivedita Yadav, KP. Sharma. Alterations in biochemical and histopathological profile of liver in distillery soil leachate treated swiss albino mice (*Mus musculus* L.). Pharmacology online. 2009;3:1047-1053.
- Weleh II, Weleh IE, Green IK. 72626 Impact of (ELIOZU) Dumpsite Leachates on some haematological parameters in wistar rats. International Journal of Research and Reports in Hematology. 2021;4(2):70-78.

Article no.IJR2H.72626.

- Zulfahmi I, Ridwan A, Djamar TFL. Perbahanstrktur histolog is insangdanikannila (*Oreochromis niloticus* Linnaeus 1758) yang terpaparmerkuri [Histological changes of liver and gill of Nile Tilapia (*Oreochromis niloticus* Linneus 1758) after mercury exposure]. Journal of Edukasidansains Biology. 2019;4(1):31-35.
- Green I. Kinikanwo, Oriji, K. Vadunume, 6. Weleh I. Ikechukwu. Impact of eliozu port harcourt landfill leachate on some reproductive hormones in female wistar rats. International Journal of Research and Reports in Gynaecology. 2020;3(1):20-24.

Article no.IJRRGY.56520

- Ogbonna VA, Nwankwoala HO, Lawal O. Impacts of landfill on groundwater quality in Eligbolo-Eliozu, Obio/Akpor Local Government Area, Rivers State. Nigeria. African Journal of Basic and Applied Sciences. 2016;8(4):232-239.
- Vaccari M, Torretta V, Collivignarelli C. Effect of improving environmental sustainability in developing countries by upgrading solid waste management techniques: A case study. Sustainability, 2012;4:2852–2861.
- 9. Chattopadhyay S, Bhaumik S, Nag CA, Das GS. Arsenic induced changes in growth development and apoptosis in neonatal and adult brain cells in vivo and in tissue culture. Toxicology letter. 2002;128:73-84.
- Jomova K, Vondrakova D, Lawson M, Valko M. Metals oxidative stress and neurodegeration disorders. Molecular cell Biochemistry. 2010;335:91-104.
- 11. Wright RO, Baccarelli A. Metals and Neurotoxicology. Journal of Nutrition. 2007;137:2809-2813.

- 12. Alimba CG, Gandhi D,Sivannesen S. Bhanarkar MD, Naoghare PK, Bakere AA, Krishnamorthi K. Chemical characterization of simulated landfill soil leachates from Nigeria and India and their cytotoxicity and DNA damage inductions on three human cell lines. Chemosphere 2016;164:469-479
- Park E, Yoon J, Choi K, Park K. Induction of chronic inflammation in mice treated with titanium dioxide nanoparticles by intratracheal. Instillation. 2009;260:37-46.
- Lanning LL, Creasy DM, Chapin RE, Mann PC, Barlow NJ, Regan KS. Recommended approaches for evaluation of testicular and epididymal toxicity. Toxicological pathology. 2002;30:507-520.
- 15. Gartner LP, Hiatt JL. Colour textbook of Histology.2nd edition New York Saunders. 2001:246-265.
- Neil A. Bhowmicl, Eric G Neilson and Harold L. Moses. Stromal fibroblasts in cancer initiation and progression. Nature. 2011;432(7015):32-337.
- Roozendaal Benno, Bruse S,Mc Ewen, Sumantra Chattarji. Stress, Memory and the Amygdala. National Review of Neuroscience. 2009;10(6):423-433.
- 18. Beatriz M, Lopes S. Diagnostic histochemistry in neuropathology. Pathology Elsevier. 2019;36:71-82.
- 19. Vandenberg SR. Desmoplastic infantile ganglioglioma and desmoplastic cerebral astrocytoma of infancy. Bbrain pathology. 1993;3:275-281.
- 20. Kepes JJ, Pleomorphic Xanthoastrocytoma: the birth of diagnosis and concept. Brain Pathology. 1993;3:269-274.
- Keppes JJ, Rubinstein LJ, Eng LF. Meningiocerebral glioma of young subject with relatively favourable prognosis of young subjects with relatively favourable prognosis. A study case of 12 cases. 44:1839-1852.
- 22. Iyke I. Weleh, Owunari A. Georgewill Victor D. Dapper.. Effect of Port Harcourt (Eliozu) landfill leachates on oxidative stress using oxidative stress markers in Wistar rats. IOSR Journal of Environmental Science, Toxicology and Food Technology (IOSR-JESTFT). 2020; 14(4):01-04.

lyke et al.; J. Pharm. Res. Int., vol. 35, no. 29, pp. 17-23, 2023; Article no.JPRI.108099

23. Akinbola Temitayo, Adetutu Adeyemi, Olajumoke A. Morenikeji and Adekunle Bakere. Hospital waste incinerator bottom ash leachate induced cytogenetoxicity in Allum cepa and reproductive toxicity in mice. Toxicology and Industrial Earth. 2011; 27(6):505-514.

© 2023 lyke et al.; This is an Open Access article distributed under the terms of the Creative Commons Attribution License (http://creativecommons.org/licenses/by/4.0), which permits unrestricted use, distribution, and reproduction in any medium, provided the original work is properly cited.

Peer-review history: The peer review history for this paper can be accessed here: https://www.sdiarticle5.com/review-history/108099